CORONARY ARTERY ANATOMY

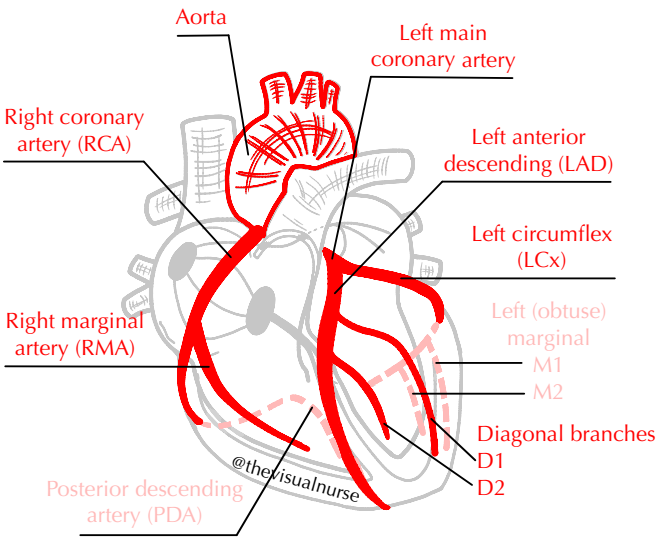

Illustrative purposes only. Exceptions exist

@thevisualnurse
thevisualnurse.com

NOTES: