



Clinical MRI Notes

Body Part: Shoulder

Landmark: Coracoid Process

Coil: 3 Channel Shoulder

Notes:

- Optimal positioning will be external rotation of elbow to open glenohumeral joint.
- Due to breathing, saturation bands and padding will be important to reduce breathing motion.
- Coronal-oblique = perpendicular to GHJ
- Sagittal-oblique = parallel to GHJ

Plotting for Axial Shoulder



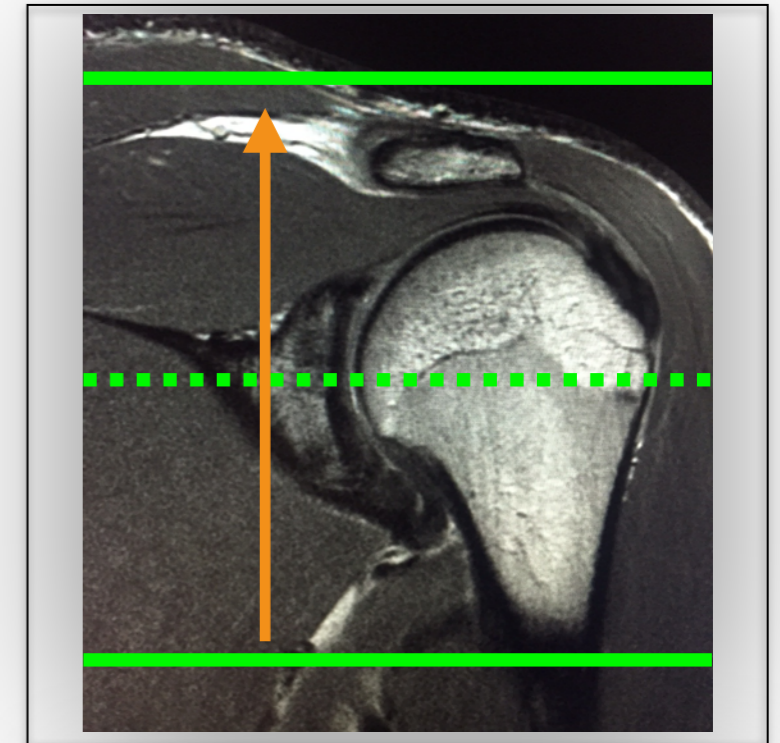

Plotting for Coronal Oblique Shoulder



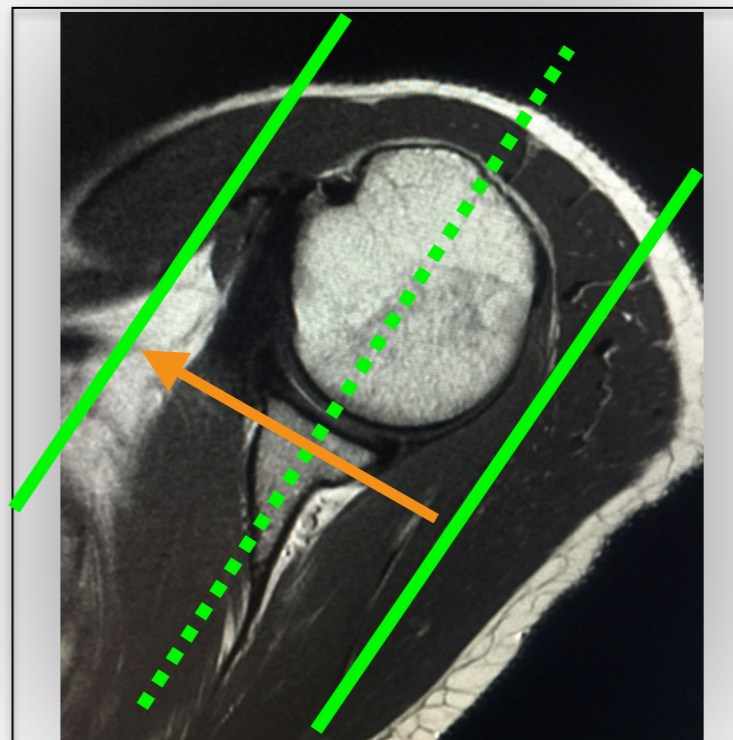

Plotting for Sagittal Oblique Shoulder

